



/ / / /

%

:

:

:

:

:

$$\frac{6}{15}$$

$$GCSs = \frac{4}{15}$$

/ /  
( )

(MCA)

.( )

CT .

(% )

(% )

ICU

.( )

(% )

.( )

.( )

.( )

.( )

.( )

$$\left(\frac{3}{5} = \quad\right)$$

ICU

CT

)

$$GCSs = \frac{13}{15}$$

$$\left(\frac{3}{5} = \quad\right)$$

$$GOS = \frac{4}{5}$$

$$\left(\frac{4}{5}\right)^+$$

<sup>1</sup> SAH

<sup>2</sup> ICH

<sup>3</sup> SDH

<sup>4</sup> IVH



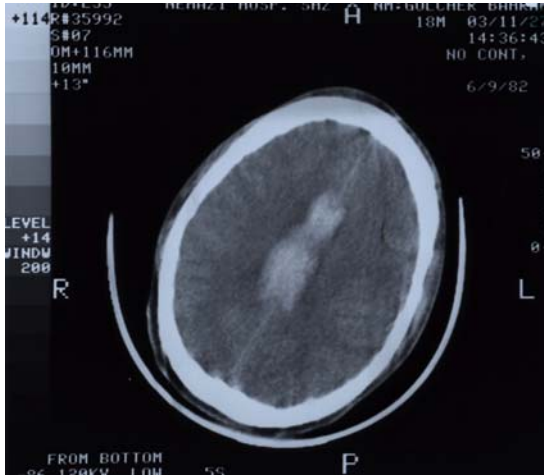

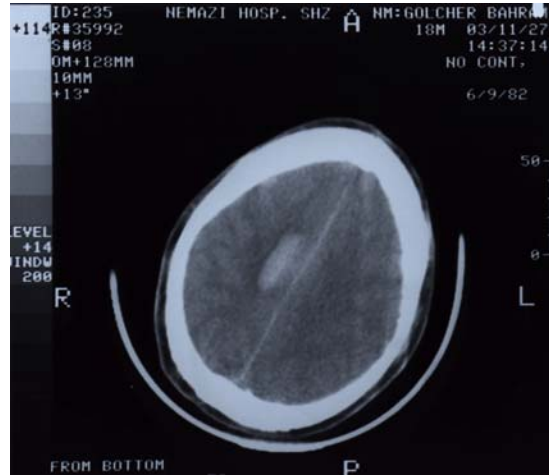

CT:



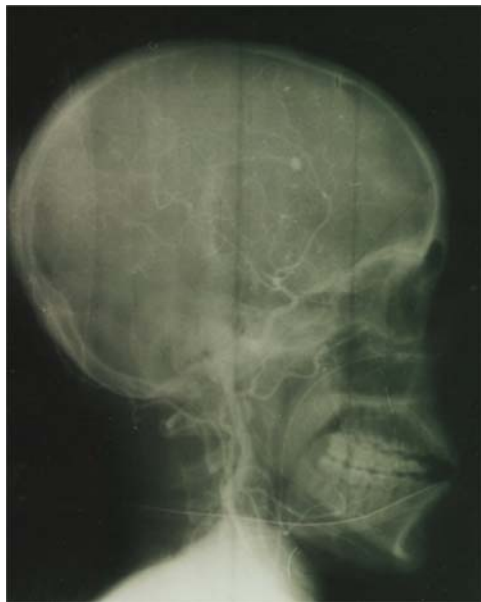

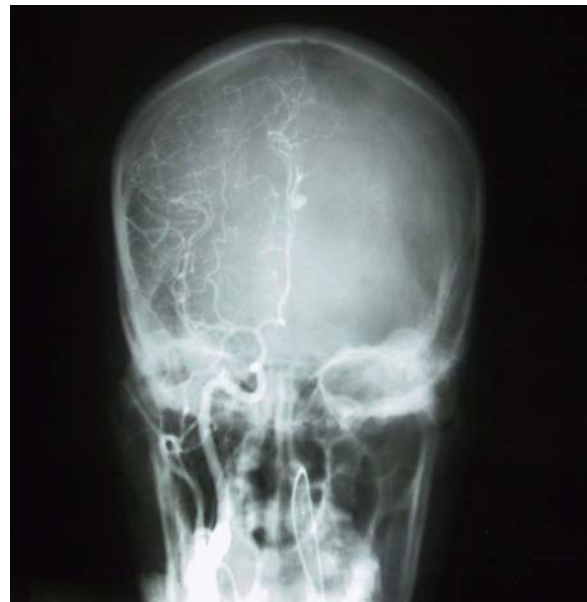

( )

- 1 True
- 2 False
- 3 Mixed
- 4 Dissecting

## References:

1. Uzan M, Cantasdemir M, Seckin MS et al: Traumatic intracranial carotid tree aneurysms. *Neurosurgery*, 1998, 43(6): 1314-1322.
2. Kassell NF, Torner JC, Haley EC Jr et al: The international cooperative study on the timing of aneurysm surgery: Part I. Overall Management Results. *J Neurosurg*, 1990, 73: 18-36.
3. Holmes B, Harbaugh RE: Traumatic intracranial aneurysm: a contemporary review. *J Trauma*, 1993; 35: 855-860.
4. Kumar M, Kitchen ND: Infective and traumatic aneurysms. *Neurosurg Clin N Am*, 1998, 9: 577-586.
5. Amagassa M, Onuma T, Suzuki J et al: Traumatic anterior cerebral artery aneurysm: experiences of 4 cases and review of the literature. *Surg Neurol (Tokyo)*, 1986, 4: 1584-1592.
6. Lath R, Vaniprasad A, kat E et al: Traumatic aneurysm of the callosomarginal artery. *J Clin Neurosci*, 2002, 9(4): 466-468.
7. Asari S, Nakamura S, Yamada O et al: Traumatic aneurysm of peripheral cerebral arteries. *J Neurosurgery*, 1977, 46: 795-803.
8. Aarabi B: Traumatic aneurysms of brain due to high velocity missile head wounds. *Neurosurgery*, 1988, 22: 1056-1063.
9. Haddad FS, Haddad GF, Taha J: Traumatic intracranial aneurysms caused by missiles: their presentation and management. *Neurosurgery*, 1991, 28: 1-7.
10. Rahimizadeh A, Abtahi H, Daylami MS et al: Traumatic cerebral aneurysms caused by shell Fragments. *Acta Neurochir*, 1987, 84: 93-98.
11. Levy ML, Razai A, Masri LS et al: The Significance of subarachnoid hemorrhage after penetrating cranio cerebral injury: correleations with angiography and outcome in civilian population. *Neurosurgery*, 1993, 32: 532-540.
12. Du Trevou MD, Van Dellen JR: Penetrating stab wounds to the brain: The timing of angiography in patients presenting with the weapon already removed. *Neurosurgery*, 1992, 31:905-912.
13. kieck CF, De Villiers JC: Vascular lesions due to transcranial stab wounds. *J Neurosurg*, 1984, 60: 42-46.
14. jakobson KE, Carlsson C, Elfverson J et al: Traumatic aneurysms of cerebral arteries, a study of five cases. *Acta Neurochir*, 1984, 71: 91-98.
15. O'Brien D, O'Dell MW, Eversol A: Delayed traumatic cerebral aneuysms after brain injury. *Arch Phys Med Rehabil*, 1997, 78: 883-885.
16. Amirjamshidi A, Rahmat H, Abbasioun K: Traumatic aneurysms and arteriovenous fistula of intracranial vessels associated with penetrating head injuries occurring during war: principles and pitfalls in diagnosis and management. *J Neurosurg*, 1996,84: 769-780.
17. Benoit BC, Wortzman G: Traumatic cerebral aneurysms, clinical features and natural history. *J Neurol Neurosurg Psychiatry*, 1973, 36: 127-138.

18. Perlmutter D, Rhoton AL: Microsurgical anatomy of the distal anterior cerebral artery. *J Neurosurg*, 1978, 49: 204-228.
19. Buckingham M, Crone KR, Ball WS et al: Traumatic intracranial anterior cerebral artery. *J Neurosurg*, 1978, 22: 398-408.
20. Fleischer AS, Patton JM, Tindall GT: Cerebral aneurysms of traumatic origin. *Surg Neurol*, 1975, 4: 233-239.