



تاریخ دریافت ۸۳/۱۱/۲۸، تاریخ پذیرش ۸۴/۰۴/۱۵

()

(.)

(.)

()

()

³ One Bone Forearm Reconstruction

⁴ Hey Groves

⁵ Green Wood

⁶ Ulnar Dysmelia

(.)

Jamar

Pinch Grip Power Grip

() C

()

(.)

) II

(.) (

%

Lazy S

()

(.)

Wedge

«

»

(.)

()

Pinch Power Grip

Grip

()

()

³ Ulnar Club Hand
⁴ Vitale

¹ Kummel
² Ogden

(.)

(.)



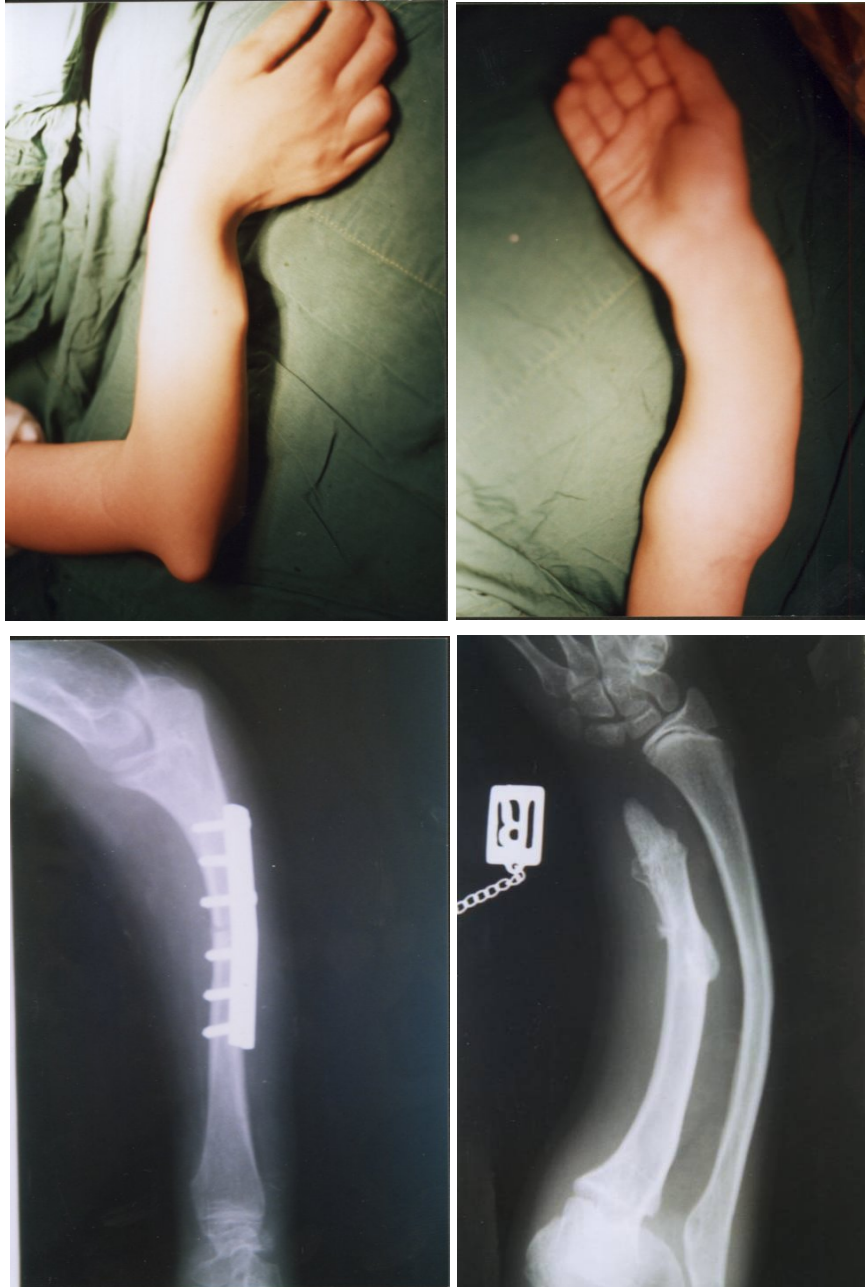

References:

1. Allende C, Allende BT Post- Traumatic One Bone Forearm Reconstruction. J Bone Joint, 2004, 86- A (2): 364, 369.
2. Castle ME. One Bone Forearm. J Bone Joint surg, 1974, 56-A (6): 1223-1227.
3. Kitano K, Tada K. One Bone Forearm for partial Defect of the Ulna. J pediater orthop, 1975, 5 (3): 290- 293.
4. Rodgers WB, Hall JE. One Bone Forearm as a Salvage procedure for Recalcitrant Forearm Deformity in Hereditary Multiple Exostosis. J Pediatr Orthop, 1993, 13 (5); 587- 591.
5. Ogden JA, Watson HK, Bohne W. Ulna Dysmelia. Bone Joint Surg, 1976, 58-A (4): 467- 475.
6. Tonkin MA: Ulna Longitudinal Deficiency. In Green D, Hotchkiss RN, Pederson WC, (eds), Green's operative Hand Surgery. Pennsylvania, Churchill Livingstone, 358-368.
7. Mccarrol HR. Congenital Anomalies, A 25-years Overview. J Hand Surg, 2000, 25-A (6): 1007- 1032.
8. Peterson CA, Maki S, Wood MB. Clinical Results of the One Bone Forearm. J Hand Surg, 1995, 20- A (4): 609- 618.